

(Formulated by the Netherlands Equine Veterinary Association of the Royal Netherlands Veterinary Association. The pre-purchase examination was performed using the handbook "De veterinaire keuring van het paard" issue 2007 as a guidance).

Signalment

Name: Cassiopeia IMS 2  
 Breed or type: Zangersheide  
 Studbook no: 056075 2555 22217  
 Microchip number: 528 21000 462 2831  
 Pedigree: Cash de Plessis x Conway  
 Age: 02.04.17 Sex: mare  
 Coat colour: bay Height at withers ±:

Markings

Head: of passport  
 LF: \_\_\_\_\_  
 RF: \_\_\_\_\_  
 Other: \_\_\_\_\_



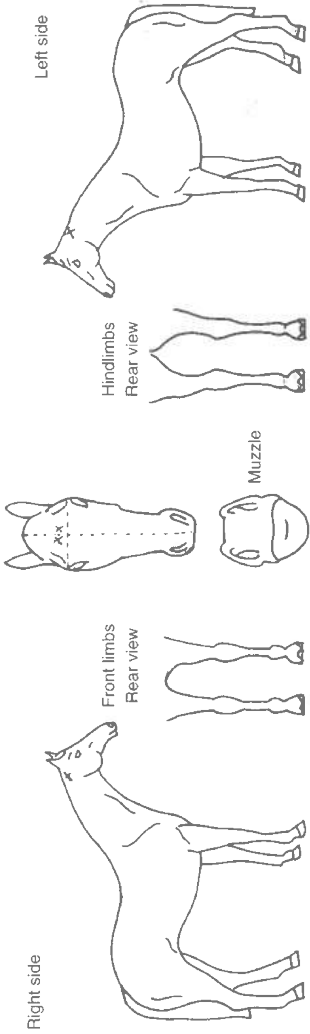

Evidence seen of possible behavioural vices? yes / no (If yes: detail: \_\_\_\_\_)  
 Blood collected and put into custody by the examining veterinary surgeon? yes / no  
 Blood sample tested for prohibited substances at client's request? yes / no

Veterinary practice (stamp):  
**ZEDDAM EQUINE CLINIC**  
 Hank van Campen DVM  
 Tel. +31(0)314 - 663000  
 info@zdpz.nl

CONCLUSION:  
Positive advice based on clinical examination

Thus examined and reported by me:  
HJ van Campen  
 veterinary surgeon in:  
Zeddam NL  
 This report can relate only to the appearance on the date of examination: 7th November 2022  
 Signature of examining veterinary surgeon: \_\_\_\_\_

Signature of Client: H. van Campen

General and clinical examination

conformation and stance  normal  abnormal  
 condition   
 skin and coat   
 mucous membranes   
 lymph nodes   
 eyes and eyelids   
**Respiratory system**  
 respiration at rest   
 type of respiration   
 spontaneous coughing   
 larynx sensitivity   
 respiration after exercise   
 abnormal sounds   
 laryngoscopy performed   
 laryngoscopy findings   
**Circulatory system**  
 peripheral circulation   
 heart at rest   
 heart after exercise   
**Digest. system** (ext. insp.)   
 mouth, teeth, tongue   
**Urogen. system** (ext. insp.)   
 tail tone   
 correction reflexes   
 coordination

Inspection, palpation and eventual percussion

head  normal  abnormal  
 neck   
 withers   
 back   
 croup   
 left frontlimb   
 right frontlimb   
 left hindlimb   
 right hindlimb   
**Hooves**  
 horn quality   
 hoof percussion   
 hoof shape even / uneven higher than  
 shoeing not / front and hind / normal / normal  
 type of shoeing

Flexion tests:

Forced flexion:  
 LF not sensitive / sensitive LF  ± + ++  
 RF not sensitive / sensitive RF  ± + ++  
 LH not sensitive / sensitive LH  ± + ++  
 RH not sensitive / sensitive RH  ± + ++

Number of X rays: 07.06.2022 22+17

Assessment of radiographs:

	LF	RF	LH	RH
Navicular bone	2			
Fetlock joint	1			
Sesamoid bones	1-2			
Tarsal joint	1			

Fragments +

	LF	RF	LH	RH
Fetlock joint				
Fetlock joint				
Stifle joint				
Stifle joint				
Tarsal joint				
Tarsal joint				
Fetlock joint				
Fetlock joint				

Radiological exam of other parts / extra findings:

Neck & back: acceptable

Other remarks:

normal  abnormal  
 Walking on hard surface straight line   
 small circle on the left   
 Trotting on hard surface straight line   
 small circle on the left   
 Trotting on soft surface small circle on the left   
 small circle on the left   
 Canter on soft surface small circle on the left   
 small circle on the right