

## B. Prepurchase examination record

Client

Veterinarian

Name	
Street	Tierärztliche Pferdepraxis
Address	Heinrich Nagel
Phone	Grenzwall 12
Fax	21521 Düsseldorf
E-Mail	Tel.: 0170 - 4189167

Third person (Section 11 General Conditions)

Buyer       Vendor

Name	
Street	
Address	
Phone	
Fax	
E-Mail	

Place and date of examination

Negerubotel 24.01.2023

People present

Was the horse tried out?

yes  no      Irregularities

unknown

FEI/Equine passport available  not available  Identification number: 528003201806693

Transponder \_\_\_\_\_ not controlled  not found  528210004864335

Food-producing animal  Non-food-producing animal  Appendix does not exist  Appendix not filled out

Identification

aka Ice Ice Baby

conforms with FEI/Equine passport

Name: Nisabella O Breed: Warmblood

Sex: mare Colour: chestnut

Age (teeth): 5y. Brand: /

Markings: \_\_\_\_\_

### I. General examination

Body condition  normal \_\_\_\_\_

Coat and skin  normal \_\_\_\_\_

Conspicuous scars  no  yes \_\_\_\_\_

Skin tumours  no  yes \_\_\_\_\_

Contract No.

**122112**

© Hippiatrika Verlag Baden-Baden, 3rd edition 2016. All rights reserved.

Rectal temperature	<b>37.8</b>	°C	_____
Pulse quality	<input checked="" type="checkbox"/>	normal	_____
Rate at rest	<b>38</b>	/min.	_____
Respiration	<input checked="" type="checkbox"/>	normal	<input type="checkbox"/> difficulties on inspiration _____
Pulse at rest	<b>14</b>	/min.	<input type="checkbox"/> difficulties on expiration _____

## II. Examination at rest

Nervous system	<input checked="" type="checkbox"/>	normal	_____
Any indications of paralysis and problems of the central nervous system			_____
Eyes	<input checked="" type="checkbox"/>	normal	_____
Anterior segment including lids, conjunctiva, cornea, anterior chamber, iris and adnexa	<input checked="" type="checkbox"/>	normal	_____
Posterior segment including lens, vitreous humour and retina	<input checked="" type="checkbox"/>	normal	_____
	<input checked="" type="checkbox"/>	Mydriasis	yes <input type="checkbox"/> no <input checked="" type="checkbox"/> (Please observe status of food)
Behaviour	<input checked="" type="checkbox"/>	normal	_____
Respiratory system			_____
Cough reflex	<input checked="" type="checkbox"/>	normal	_____
Auscultation of the trachea	<input checked="" type="checkbox"/>	normal	_____
Auscultation of the lungs	<input checked="" type="checkbox"/>	normal	_____
Following respiratory stimulation (rebreathing exam, closure of nostrils or via medication)	<input checked="" type="checkbox"/>	normal	_____
Heart	<input checked="" type="checkbox"/>	normal	_____
Oral cavity, teeth (rostral aspect)	<input checked="" type="checkbox"/>	normal	_____
External genitalia	<input checked="" type="checkbox"/>	normal	_____
Visual examination and palpation			_____
Faeces consistency	<input checked="" type="checkbox"/>	normal	_____
Drug testing	<input type="checkbox"/> urine <input type="checkbox"/> blood <input type="checkbox"/> immediately examined <input checked="" type="checkbox"/> not examined <input type="checkbox"/> different handling		

### III. Examination of the locomotor system

Visual inspection and palpation of the neck, back, croup, chest and abdominal region

normal

Visual inspection and palpation of the limbs

L. F.: normal

R. F.: normal

L. H.: normal

R. H.: normal

Shoeing  normal both front hooves

Examination of the horse at walk and trot in hand – straight up and back – on firm ground

normal

#### Flexion tests

Pain on turning  no  yes

Flexion of limbs (standard, 1 min, +, ++, +++)

L. F.:  neg.  pos. \_\_\_\_\_ L. H.:  neg.  pos. \_\_\_\_\_

R. F.:  neg.  pos. \_\_\_\_\_ R. H.:  neg.  pos. \_\_\_\_\_

Pain while flexing/flexion mechanically impossible \_\_\_\_\_

Hoof tester

negative

Neurologic abnormalities

no

Additional examination

/

### IV. Examination during/following exercise (heart, respiratory system, locomotory system)

(Horse should be exercised until it shows rapid respiration)  lunged  without side-reins  ridden  running free

Locomotory problems  no  yes \_\_\_\_\_

Abnormal respiratory sounds  no  on inspiration  on expiration

Breathing problems  no  yes \_\_\_\_\_

Coughing, nasal discharge  no  yes \_\_\_\_\_

Auscultation Heart  normal

Lungs  normal

#### Pulse and respiratory rates following exercise

	Rate at rest	Immed. follow. exercise	After <u>10</u> minutes	After ____ minutes
Pulse	<u>38</u>	<u>76</u>	<u>40</u>	<u>/</u>
Respiration	<u>14</u>	<u>48</u>	<u>14</u>	<u>/</u>

Rapid respiration after 7 minutes at the trot and/or 7 minutes at the gallop

## 2.) Additional radiographic examination

Stifle

[2 views::

90-115°, 0/180°

L.:  
(90-115°)

*without special findings*

L.:  
(0/180°)

*without special findings*

R.:  
(90-115°)

*without special findings*

R.:  
(0/180°)

*without special findings*

Spinal processes:

{thoracic/lumbar}

[90°, respectively, 270°]

number of radiographs:

**18**

## 3.) Additional radiographs (special supplementary radiographs for purpose of control)

Navicular bone

(90° and tang.)

L. F. (90°):

\_\_\_\_\_

L. F. (tang.):

\_\_\_\_\_

R. F. (90°):

\_\_\_\_\_

R. F. (tang.):

\_\_\_\_\_



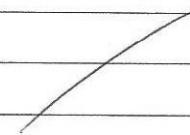

Pedal joint

{flexed, 45° and  
315° on Oxspring  
block}

L. F. (45°):

\_\_\_\_\_

L. F. (315°):

\_\_\_\_\_

R. F. (45°):

\_\_\_\_\_

R. F. (315°):

\_\_\_\_\_



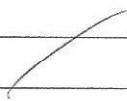

Fetlock joint

{4 views, 0°, 45°,  
90°, 315°}

L. F. (0°):

\_\_\_\_\_

L. F. (45°):

\_\_\_\_\_

L. F. (90°):

\_\_\_\_\_

L. F. (315°):

\_\_\_\_\_

R. F. (0°):

\_\_\_\_\_

R. F. (45°):

\_\_\_\_\_

R. F. (90°):

\_\_\_\_\_

R. F. (315°):

\_\_\_\_\_



## 4.) Other radiographs

\_\_\_\_\_

\_\_\_\_\_

\_\_\_\_\_

\_\_\_\_\_

## V. Other and/or special examinations

### a) Radiographic examinations

Findings described (according to "Röntgenleitfaden", i.e. German Guidelines for reporting radiographic purchase examination)

yes  no

#### 1.) Standard

Toe  
(Dorsoproximal-palmarodistal,  
Oxspring)

L. F.:

without special findings

Toe  
(90°, Overview)

L. F.:

without special findings

R. F.:

without special findings

L. H.:

without special findings

R. H.:

without special findings

Tarsus,  
(2 views: 45-70°,  
90-135°)

L.:  
(45-70°)

without special findings

L.:  
(90-135°)

without special findings

R.:  
(45-70°)

without special findings

R.:  
(90-135°)

small structural changes in the surface dorsal  
of the talus

Tarsus  
(3rd view, 0°)  
recommended

L.:

without special findings

R.:

without special findings

### C. Summary report



Following the prepurchase examination performed today, no evidence could be found of health problems that could influence the state of health.

## Examination requirements

suitable     not suitable \_\_\_\_\_

Reasons: \_\_\_\_\_

Negerubotel 24.01.2023  
(Place, date)

(Place, date)

(Client or legal representative) **Tierärztliche Pferdepraxis**

Heinrich Nagel

Grenzwert 12

~~21521 Düsseldorf~~

(Veterinarian) Tel.: 0170 - 4189167

Tel.: 0170-4189167

Additional/further examinations (e.g. rectal, vaginal, laboratory, complete examination of the oral cavity, haematology, blood chemistry, analysis for infectious diseases e.g. EIA, EHV, CEM)

normal